Fragile X Syndrome in a Colombian Family

Wilmar Saldarriaga-Gil¹, Randi Hagerman², María Jimena Salcedo³, Flora Tassone⁴, Julián Ramirez-Cheyne⁵, Marisol Silva⁶

SUMMARY

A study was performed on a family from Cali, Colombia in which nine patients were evaluated, three of which presented with intellectual disability with no previous etiological diagnosis.

The proband was diagnosed with Fragile X syndrome by DNA molecular testing and, cascade testing, performed on all available family members, identifying two additional individuals with the full mutation and four carriers of a premutation allele.

With this report we seek to contribute to Colombian epidemiology of the syndrome and emphasize the importance of diagnosis to provide a comprehensive and specific treatment to those affected. Further we seek to identify premutation carriers in their families or women with a full mutation without the classic phenotype for genetic counseling and education about potential associated pathologies.

KEY WORDS

FMRP; Fragile X Syndrome; Genetic Counseling; Intellectual Disability

⁵ Doctor and Surgeon, Master in Biomedical Sciences. Universidad de Valle.

⁶ Bachelors of Science in Genetics, United States. Correspondencia: Wilmar Saldarriaga-Gil, wsaldarriaga0608@yahoo.com

Recibido: noviembre 26 de 2016 Aceptado: julio 16 de 2017

Cómo citar: Saldarriaga-Gil W, Hagerman R, Salcedo MJ, Tassone F, Ramírez-Cheyne J, Silva M. Fragile X Syndrome in a Colombian Family. latreia. 2018 Ene-Mar;31(1):76-85. DOI 10.17533/udea.iatreia.v31n1a07.

¹ Professor of Department of Morphology, Gynecology and Obstetrics, Universidad del Valle.

² Medical Director, Medical Investigation of Neurodevelopmental Disorders (MIND) Institute, Professor and Endowed Chair in Fragile X Research, Pediatric Child Development & Behavior, Autism, Neurodevelopmental Disorders, University of California, Davis Medical Center, Sacramento, CA, USA.

³ Physician and Surgeon, Congenital and Perinatal Malformations Group, Medical Genetics and Dysmorphology, Universidad del Valle.

⁴ Medical Investigation of Neurodevelopmental Disorders (MIND) Institute, University of California, Davis Medical Center, Sacramento, CA, USA.

RESUMEN

Sindrome X frágil en una Familia Colombiana

Se realizó un estudio descriptivo a una familia de Cali, Colombia, en el cual se evaluaron nueve pacientes, tres de los cuales presentaban discapacidad intelectual sin diagnóstico etiológico anterior. El caso índice fue diagnosticado con el síndrome X frágil mediante pruebas moleculares de ADN. Se realizaron pruebas en cascada a todos los miembros de la familia disponibles, identificando dos individuos adicionales con la mutación completa y cuatro portadores del alelo con pre mutación. Con este informe pretendemos contribuir a la epidemiología colombiana del síndrome v destacamos la importancia del diagnóstico etiológico de la discapacidad intelectual y proporcionar un tratamiento integral y específico a las personas afectadas. Además se busca identificar a los portadores de la pre mutación o mujeres con mutación completa sin fenotipo clásico para el asesoramiento genético y la educación sobre posibles patologías asociadas.

PALABRAS CLAVE

Consejería Genética; Discapacidad Intelectual; FMRP; Síndrome de X Frágil

INTRODUCTION

Fragile X Syndrome (FXS, OMIM 300624) is a genetic disease inherited through the X chromosome and falling under the umbrella of the trinucleotide repeat disorders. FXS is caused by changes in the number of CGG repeats, greater than 200, in the 5'UTR of the Fragile X Mental Retardation 1 (*FMR1*) gene mapping on Xq27.3, producing methylation of this gene and preventing the transcription and consequently the absence of Fragile X Mental Retardation protein (FMRP) (1, 2).

FXS prevalence has been estimated at one in 5000 males and one in 4000-8000 females (3). No epidemiological data are available in Colombia. The FXS phenotype of those affected is variable and is more evident in men after adolescence, who can present with intellectual disability (ID) ranging from mild to severe; physical findings, including long face, large or winged ears, and macroorchidism are often observed (4, 5). Approximately 25 percent of women with the full mutation have ID with an IQ below 70. However, up to 70 percent may present deficits in learning including executive functions and emotional difficulties (6, 7) and May, or may not, present typical facial features (4). Premutation carriers with repetition of CGG triplets between 55 and 200, are at high risk to develop Fragile X-associated Tremor/Ataxia Syndrome (FXTAS) or Fragile X-associated Primary Ovarian Insufficiency (FXPOI) (8, 9, 10).

The aim of this publication is to report a family affected by fragile X syndrome and contribute to the Colombian epidemiology of this syndrome. Also, we would like to emphasize the importance of identifying and diagnosing affected individuals with a premutation and a full mutation without phenotype for genetic counseling and education on associated pathologies.

MATERIALS AND METHODS

A sample of peripheral blood leukocytes was obtained by pricking a finger and removing 2 drops of blood immediately placed on a special collection paper - 903^{TM} Protein Saver Card (WhatmanTM), Blood spots card were saved at room temperature from each of the subjects included in the study. In partnership with the MIND Institute at the University of California, Davis, a PCR screening test, using specific primers that amplify the area of the *FMR1* gene containing the CGG repeat, was used to detect the presence of an expanded allele. The PCR approach was performed directly on the blood spot cards as previously described (11, 12).

Signed informed consent forms were obtained from all participants accordingly to the University of California, Davis, Institutional Review Board-approved human subject protocols.

RESULTS

Here we report the study of a family through an index case that was referred to the medical genetics and dysmorphology consultation at Hospital Universitario del Valle for further evaluation due to the presentation of ID of unknown etiology and typical facies. Clinical findings suggested the presence of FXS and a DNA molecular screening test was performed. The FXS diagnosis was confirmed and cascade testing was performed on all family members who agreed to participate to the study, which included six women and two additional relatives with ID and physical characteristics of FXS.

DNA testing

Using PCR analysis identified four patients with the number of CGG triplets in the premutation range (55-200 CGG repeats) and two patients with greater than 200 CGG repeats (full mutation)

Proband, III-4

A 19-years-old male who attends a medical genetics consultation at Hospital Universitario del Valle, was referred by a clinical neurologist, with a diagnosis of ID of unclear origin, possibly genetic due to the presence of facial dysmorphism.

Son of a 30-years-old woman, G1P1, with a history of an uncomplicated pregnancy, cesarean delivery for dystocia, birth weight 2500 gr. During childhood fulfilled neurodevelopmental milestones: first words at 7 months, walking at 12 months and sphincter control at 3 years of age. At 4 years old he had a convulsive episode that was not further studied. Started school at 5 years but began having learning problems, exhibiting hyperactivity and poor response obeying orders.

His teachers, the school psychologist and his parents concluded that the child had ID; not using the diagnostic aid of a neuropsychological test. Therefore, his mother decided to place him in a special school starting at second grade.

As part of his medical history he presented divergent strabismus in the left eye that required surgical management. Currently he has partial reading capabilities, can not write, he manages to count but not to add. Attends sports practices for swimming and soccer.

On physical examination height 179 cm, weight 89 kg, BMI 27.8 kg /m2. As particular features he has a long face, large ears and prognathism. Normal hearing screening. He remains attentive and collaborates during the evaluation and shows no aggressiveness. He uses a language with few words, non-repetitive (Figure 1).

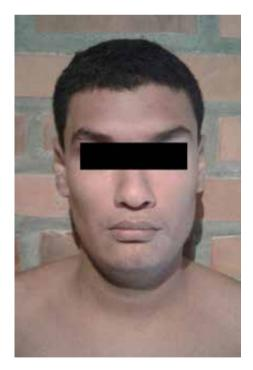

Figure 1. Proband, III-4. A 19-years-old male with full mutation. Facial features include long face, prognathism and large ears

Case 2, III-1

Case 2 is a 19-years-old, male, without pre and perinatal complications. The mother affirms that he has ID evidenced by teachers and the psychologist at school; no neuropsychological or IQ testing during childhood.

He is currently enrolled in ninth grade through an inclusion program for academic support. He has had attention deficit hyperactivity disorder (ADHD) since childhood and delay in reaching developmental milestones. Recurrent crying at night, he has exaggerated tantrums, enuresis and inadequate toilet training until the age of 8 years.

Medical history revealed two tonic-clonic seizure episodes, which were handled with valproic acid for a year and recurrent otitis media. Underwent adenoidectomy, hydrocele repair and removal of 17 supernumerary teeth. Currently the patient is behaviorally sociable and not aggressive; however, in particular situations, such as gathering with large groups of strangers and/or loud noises he show high levels of anxiety.

On physical examination height 179 cm, weight 113 kg, BMI 35.29 kg/m2, cephalic perimeter: 60 cm, long face, broad forehead, synophrys, high palate, prognathism, large ears (7.5 cm x 4,5 cm), joint hypermobility (Beighton 5/9), thoracolumbar scoliosis and abdominal striae (Figure 2).

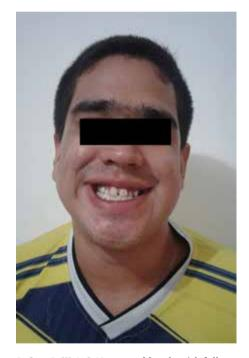

Figure 2. Case 2, III-1. A 19-years-old male with full mutation. Special findings include long face, broad forehead, synophrys, and prognathism

Case 3, II-1

Case 3 is an adult male, 37-years-old, with mild ID and typical facial features. To date he has not had any diagnosis. He is the son of a 42-year-old woman, G5P4, Pregnancy was without any medical complications, with adequate prenatal care, and two ultrasounds reported normal and vaginal delivery at full term pregnancy. At birth, parents were notified of premature closure of the anterior fontanelle, however, in follow up appointments head circumference was reported to be normal. At 8 months he was diagnosed with meningitis, for which he received inpatient antibiotic treatment. He walked at 14 months. He experienced delay in language: the first syllables were pronounced at 18 months, constructing appropriate sentences at the age of 5 years. At 4 years he required adenoidectomy. Started school at age 7, showing significant learning difficulties, no reported neuropsychological or IQ testing; however, he finished his high school education at the age of 19 years without achieving all the goals. He subsequently pursued studies in culinary. Currently, he has reading and writing capabilities, with difficulty in mathematics. He wears prescription glasses for severe myopia in the left eye and he experiences recurrent conjunctivitis. On physical examination, his height is 180 cm and weight 113 kg, BMI: 34.8 kg/m2, cephalic perimeter: 61.5 cm. He has long face, large ears (7.7 cm x 4.1 cm), arched palate, dental crowding, prognathism and joint hypermobility (Beighton 5/9). He remains attentive and collaborative during the evaluation and shows no aggressiveness (Figure 3).

Molecular testing for FXS using blood spot cards showed the presence of a full mutation with an expanded allele of > 200 CGG repeats in two of the cases described above (II-1 and III-1 see Figure 4a and b). The proband was previously tested in Cali, Colombia.



Figure 3. Case 3, II-1. A 37-years-old male with full mutation. Physical features include long face, large ears and prognathism

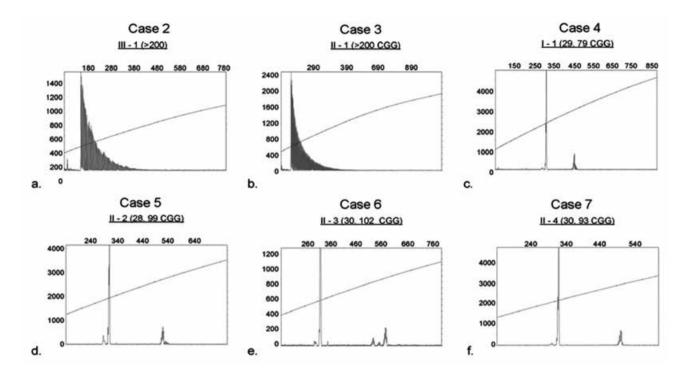

Figure 4. PCR analysis was performed for each case and CGG allele size was determined by capillary electrophoresis (CE) as shown in a–f. The X-axis indicates the size of the alleles in base pairs while the Y-axis indicates the fluorescence intensity of each allele. Plots a and b (Case 2 and Case 3) demonstrate the presence of a full mutation as reflected by the presence of uninterrupted serial peaks (13). Plots c-f (Case 4-7) show in all cases the presence of a premutation pattern, with the normal and premutation allele, which sizes are depicted in parenthesis

Cases 4, 5, 6 and 7 - Carriers of premutation allele

Cases I-1 II-2 II-3 and II-4 were four premutation women carrying an allele of 79, 99, 102 and 93 CGG repeat number respectively (Figure 4c-f). These patients of 70, 44, 45 and 50 years of age had no reproductive expectations and no history of ovarian failure before age 40 or difficulty becoming pregnant; nor referred to take medications for anxiety, depression problems or sleep disorders. On physical examination they did not have distal tremor or gait disturbance compatible with ataxia, did not report symptoms of peripheral neuropathy and no positive signs were found on evaluation, therefore it was not considered necessary to perform specialized tests such as electromyography. Furthermore, they did not show cognitive deficit. It was concluded that they did not have clinical signs of FXTAS. No brain images such as Magnetic Resonance (MRI) were available for further evaluation of these patients.

Case 8, II-5

A 51-year-old woman, reached 9th grade in school, could not continue her education because of family problems. She had no children, attempted several medical treatments without achieving pregnancy. She underwent hysterectomy at 40 years of age due to menstrual disorders that caused her excessive vaginal bleeding. Currently she denies experiencing tremor or gait disturbance. She does not take any medication and denies psychiatric problems. DNA molecular testing was not performed because she resides abroad.

The pedigree of the family including the cases identified and carrying the FMR1 mutation is shown in Figure 5.

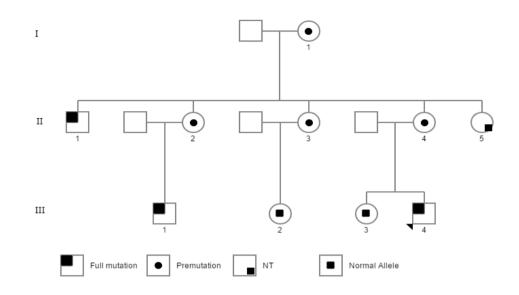

Figure 5. Pedigree of affected family. This pedigree shows the classic pattern of Fragile X Syndrome, women carrying the premutation had sons with full mutation showing the expansion in the number of the trinucleotide CGG repeats. The squares in the upper left corner denote affected males (full mutation); the central dots represent female carriers (premutation); small centered squares represent unaffected females (normal allele); the small square in the lower right corner indicates an individual that was not tested (NT); open symbols represent normal individuals

DISCUSSION

Fragile X syndrome was first described in 1943 by Martin and Bell, as an X-linked condition that causes inherited ID. In 1991 Verkerk *et al.* identify the FMR1 gene locus Xq27.3, corresponding to the fragile site sensitive to folate deficiency (FRAXA). Its mutation is described as the cause of fragile X syndrome and it is characterized by the presence of a CGG trinucleotide repeat in the in the promoter region of the FMR1 gene (14, 15, 16). Depending on the degree of the CGG expansion four classes of alleles have been defined: Class I, normal alleles with 5-45 CGG repeats; Class II with 45 to 54 CGG repeats and named intermediate or gray zone alleles; Class III or premutation alleles with 55 to 200 CGG repeats; Class IV or full mutation alleles with greater than 200 repeats (17, 18, 19).

The expansion of triplets with more than 200 CGG repeats which lead to gene methylation and lack of FMRP is considered the cause of FXS. However, the direct causes of gene silencing are epigenetic modifications (18), as the methylation of cytokines in the gene promoter and deacetylation of histone tails H3 and H4, among

others (20) lead to absence of transcription of the gene and consequently the absence of FMRP (16).

The classic phenotype of patients with FXS includes physical characteristics such as large and winged ears, with a large and elongated jaw, connective tissue abnormalities including joint hypermobility and macroorchidism (4). In addition, patients present a variable degree of ID and behavioral symptoms such as shyness, auto and hetero aggression, poor eye contact, anxiety, attention deficit hyperactivity among others (21, 22). Women with full mutation, depending on the activation rate which represents the activity of the mutated allele, may present the physical phenotype and severe ID or may not present any suggestive finding (4). Carriers of the premutation do not present specific physical characteristics. However, they possess an important risk factor for FRAXopathies, leading to 40 % of men (10, 23) and 16 % of women to present FXTAS (10, 24) characterized by distal tremors similar to that of parkinson's and an ataxic gait; 20 % of female carriers develop FXPOI (10, 25) and present an absence of menstruation before 40 years of age, including menstrual cycle disorders and decreased reproduction. Also men, as well as women, may present emotional problems, anxiety and sleep alteration, among other disorders (26, 27).

All three males affected by FXS included in this report presented the classical physical characteristics of the syndrome: long face, large ears, prognathism and connective tissue abnormalities. Additionally, they presented moderate ID and hyperactivity from childhood. However, they did not undergo neuropsychological or IQ testing, which would have documented the depth of the ID and possibly guided with better learning tools the education they received (28).

The four women who had the premutation did not have any suggestive signs or symptoms of FXTAS; however, in FMR1 premutation patients, a contrastenhanced brain MRI should be used to identify imaging findings such as hyperintensity of the middle cerebellar peduncle, hyperintensity of the white matter in different zones of the central nervous system as the pontine nuclei, the insula, the splenius of the corpus callosum and the periventricular region; and generalized severe cerebral atrophy (29, 30). With these findings, the onset of symptoms can be predicted or a baseline parameter can be anticipated (31).

Additionally, none of the female carriers reported absolute criteria of FXPOI (32). However, case 8 (II-5), who was the only woman unavailable for DNA testing, reported that she had reproductive difficulties despite having a sexual partner and reproductive desire, a finding also reported in 12.6 % of the female carriers of premutation (33). None of the carriers had learning difficulties or emotional problems.

Prevalence of FXS is estimated to be one in every 5,000 men and in one of every 4,000-8,000 women in the United States (3). In Colombia, national epidemio-logic data does not exist; In 1985 Giraldo *et al.* from the National Health Institute, performed clinical and cytogenetics studies in Colombia, diagnosing four cases in two out of three of the families studied (34). Payan, Saldarriaga *et al.* (35), reported that in Ricaurte, a small population to the north of the Valle del Cauca department exists a prevalence for FXS of one in 38 men and one in 100 women, which exceeds the prevalence reported in literature worldwide by 100 times, also using a karyotype with folate deficiency.

The family reported in this study would be the first to be diagnosed with molecular testing for FXS in Colombia with an origin other than Ricaurte. Also, in Colombia, several families with a confirmed molecular diagnosis belong to the Colombian Association of FXS, which suggests that there exists a significant number of affected persons and carriers throughout the country which need individual attention, genetic counseling and targeted treatment. Given that FXS is the primary cause of hereditary ID, it is possible that many cases are still undiagnosed.

Genetic counseling for male carriers of the premutation consists in informing that the probability of having male carrier sons is 0 % since the X chromosome in males is of maternal origin, but the probability of having female carrier daughters is 100 % and these could have children affected by the syndrome (36); information should also be given about the risk of developing FXTAS. There were no men with the premutation in this family.

Women with a premutation or a full mutation have a 50 percent risk of transmitting the affected X chromosome with the FMR1 gene alteration during each pregnancy. Women with a full mutation, with or without a clinical phenotype, have a 50 percent risk of conceiving affected male children and 35 percent risk of conceiving daughters with ID. Premutation carriers have the probability of transmitting an expanded allele depending on the number of triplets; when the range is between 55 and 99 CGG repeats, the probability is between 1.8 and 40 percent; those with more than 100 repeats have a probability of having affected children similar to that of women with full mutation (36). The women with the premutation, reported in this family: I-1, II-2 and II-4 carried an expanded allele ranging from 55 and 99 CGG repeats and II-3 had 102 CGG repeats allele; however her only daughter (III-2) had a normal allele. These patients had no reproductive expectations at the time of the diagnosis; none of them presented ovarian failure before the age of 40, distal tremors or gait alterations at the time of the evaluation; each one was given information about the risk of presenting FXTAS in the future. It was important for III-2 and III-3 to obtain a negative result which assured them that they were not carriers of an FMR1 expanded allele.

CONCLUSION

A family with a molecular diagnosis of cases with different allelic variants of the *FMR1* gene is reported. The importance of molecular diagnosis of FXS is presented; not only it is important for the affected patients but for their families, given the implications for healthy people having affected children and developing associated pathologies. Additionally, it contributes to the construction of Colombian epidemiological data on FXS.

CONFLICTS OF INTEREST

Randi Hagerman has received funding from Alcobra, Neuren, Novartis, Roche and Marinus regarding treatment studies in fragile X syndrome. R.H. has also consulted with Zynerba, Ovid regarding treatment studies in fragile X síndrome and NIH funding HD036071.

REFERENCES

- 1. Crawford DC, Acuña JM, Sherman SL. FMR1 and the fragile X syndrome: human genome epidemiology review. Genet Med. 2001 Sep-Oct;3(5):359-71.
- Coffee B, Keith K, Albizua I, Malone T, Mowrey J, Sherman SL, et al. Incidence of fragile X syndrome by newborn screening for methylated FMR1 DNA. Am J Hum Genet. 2009 Oct;85(4):503-14. DOI 10.1016/j. ajhg.2009.09.007.
- 3. Tassone F, Iong KP, Tong TH, Lo J, Gane LW, Berry-Kravis E, et al. FMR1 CGG allele size and prevalence ascertained through newborn screening in the United States. Genome Med. 2012 Dec;4(12):100. DOI 10.1186/gm401.
- Hagerman RJ, Hagerman PJ. The Physical and Behavioral Phenotype. In: Fragile X Syndrome: Diagnosis, Treatment, and Research. 3rd ed. Baltimore: JHU Press; 2002. p. 3-109.
- Online Mendelian Inheritance in Man, OMIM [Internet]. Baltimore: NCBI; 2017 [cited 2017 Sept 28]. Kniffin CL, Jackson JF. Fragile x mental retardation syndrome. Available from: https://www.omim.org/ entry/300624?search=fragile%20X%20syndrome%20 &highlight=x%20fragile%20syndrome%20syndromic
- 6. Cornish K, Turk J, Hagerman R. The fragile X continuum: new advances and perspectives. J Intellect Disabil Res. 2008 Jun;52(Pt 6):469-82. DOI 10.1111/j.1365-2788.2008.01056.x.
- Schneider A, Hagerman RJ, Hessl D. Fragile X syndrome -- from genes to cognition. Dev Disabil Res Rev. 2009;15(4):333-42. DOI 10.1002/ddrr.80.

- Garcia-Arocena D, Hagerman PJ. Advances in understanding the molecular basis of FXTAS. Hum Mol Genet. 2010 Apr;19(R1):R83-9. DOI 10.1093/hmg/ ddq166.
- 9. Sullivan SD, Welt C, Sherman S. FMR1 and the continuum of primary ovarian insufficiency. Semin Reprod Med. 2011 Jul;29(4):299-307. DOI 10.1055/s-0031-1280915.
- Hagerman P, Hagerman P. Advances in clinical and molecular understanding of the FMR1 premutation and fragile X-associated tremor/ataxia syndrome. Lancet Neurol. 2013 Aug;12(8):786-98. DOI 10.1016/ S1474-4422(13)70125-X.
- 11. Tassone F, Pan R, Amiri K, Taylor AK, Hagerman PJ. A rapid polymerase chain reaction-based screening method for identification of all expanded alleles of the fragile X (FMR1) gene in newborn and high-risk populations. J Mol Diagn. 2008 Jan;10(1):43-9. DOI 10.2353/jmoldx.2008.070073.
- 12. Filipovic-Sadic S, Sah S, Chen L, Krosting J, Sekinger E, Zhang W, et al. A novel FMR1 PCR method for the routine detection of low abundance expanded alleles and full mutations in fragile X syndrome. Clin Chem. 2010 Mar;56(3):399-408. DOI 10.1373/clinchem.2009.136101.
- 13. Chen L, Hadd A, Sah S, Filipovic-Sadic S, Krosting J, Sekinger E, et al. An information-rich CGG repeat primed PCR that detects the full range of fragile X expanded alleles and minimizes the need for southern blot analysis. J Mol Diagn. 2010 Sep;12(5):589-600. DOI 10.2353/jmoldx.2010.090227.
- 14. Oberlé I, Rousseau F, Heitz D, Kretz C, Devys D, Hanauer A, et al. Instability of a 550-base pair DNA segment and abnormal methylation in fragile X syndrome. Science. 1991 May;252(5009):1097-102.
- 15. Verkerk AJ, Pieretti M, Sutcliffe JS, Fu YH, Kuhl DP, Pizzuti A, et al. Identification of a gene (FMR-1) containing a CGG repeat coincident with a breakpoint cluster region exhibiting length variation in fragile X syndrome. Cell. 1991 May;65(5):905-14.
- Sutcliffe JS, Nelson DL, Zhang F, Pieretti M, Caskey CT, Saxe D, et al. DNA methylation represses FMR-1 transcription in fragile X syndrome. Hum Mol Genet. 1992 Sep;1(6):397-400.
- 17. Smeets HJ, Smits AP, Verheij CE, Theelen JP, Willemsen R, van de Burgt I, et al. Normal phenotype in two brothers with a full FMR1 mutation. Hum Mol Genet. 1995 Nov;4(11):2103-8.

- 18. Pietrobono R, Tabolacci E, Zalfa F, Zito I, Terracciano A, Moscato U, et al. Molecular dissection of the events leading to inactivation of the FMR1 gene. Hum Mol Genet. 2005 Jan 15;14(2):267-77.
- Tabolacci E, Moscato U, Zalfa F, Bagni C, Chiurazzi P, Neri G. Epigenetic analysis reveals a euchromatic configuration in the FMR1 unmethylated full mutations. Eur J Hum Genet. 2008 Dec;16(12):1487-98. DOI 10.1038/ejhg.2008.130.
- 20. Tabolacci E, Pietrobono R, Moscato U, Oostra BA, Chiurazzi P, Neri G. Differential epigenetic modifications in the FMR1 gene of the fragile X syndrome after reactivating pharmacological treatments. Eur J Hum Genet. 2005 May;13(5):641-8.
- 21. Reiss AL, Dant CC. The behavioral neurogenetics of fragile X syndrome: analyzing gene-brain-behavior relationships in child developmental psychopathologies. Dev Psychopathol. 2003 Fall;15(4):927-68.
- 22. Rodriguez-Revenga L, Madrigal I, Pagonabarraga J, Xunclà M, Badenas C, Kulisevsky J, et al. Penetrance of FMR1 premutation associated pathologies in fragile X syndrome families. Eur J Hum Genet. 2009 Oct;17(10):1359-62. DOI 10.1038/ejhg.2009.51.
- 23. Jacquemont S, Hagerman RJ, Leehey MA, Hall DA, Levine RA, Brunberg JA, et al. Penetrance of the fragile X-associated tremor/ataxia syndrome in a premutation carrier population. JAMA. 2004 Jan;291(4):460-9.
- 24. Cronister A, Schreiner R, Wittenberger M, Amiri K, Harris K, Hagerman RJ. Heterozygous fragile X female: historical, physical, cognitive, and cytogenetic features. Am J Med Genet. 1991 Feb-Mar;38(2-3):269-74.
- 25. Saldarriaga W, Lein P, González Teshima LY, Isaza C, Rosa L, Polyak A, et al. Phenobarbital use and neurological problems in FMR1 premutation carriers. Neurotoxicology. 2016 Mar;53:141-7. DOI 10.1016/j. neuro.2016.01.008.
- 26. Bourgeois JA, Cogswell JB, Hessl D, Zhang L, Ono MY, Tassone F, et al. Cognitive, anxiety and mood disorders in the fragile X-associated tremor/

ataxia syndrome. Gen Hosp Psychiatry. 2007 Jul-Aug;29(4):349-56.

- 27. Lozano R, Rosero CA, Hagerman RJ. Fragile X spectrum disorders. Intractable Rare Dis Res. 2014 Nov;3(4):134-46. DOI 10.5582/irdr.2014.01022.
- 28. Lozano R, Azarang A, Wilaisakditipakorn T, Hagerman RJ. Fragile X syndrome: A review of clinical management. Intractable Rare Dis Res. 2016 Aug;5(3):145-57. DOI 10.5582/irdr.2016.01048.
- 29. Hall DA, O'Keefe JA. Clinical neurogenetics: fragile xassociated tremor/ataxia syndrome. Neurol Clin. 2013 Nov;31(4):1073-84. DOI 10.1016/j.ncl.2013.04.008.
- Halket E, Wang JY, Hessl D, Rivera SM. Neuroimaging Finding in FXTAS. In: Tassone F, Hall D, editors. FX-TAS, FXPOI, and Other Premutation Disorders. 2nd ed. Switzerland: Springer; 2016. p. 71-86.
- Hagerman RJ, Hagerman P. Fragile X-associated tremor/ataxia syndrome - features, mechanisms and management. Nat Rev Neurol. 2016 Jul;12(7):403-12. DOI 10.1038/nrneurol.2016.82.
- Sherman S, Allen EG, Jesica S. Clinical manifestation and management of FXPOI. In: Tassone F, Hall DA, editors. FXTAS, FXPOI, and Other Premutation Disorders. 2nd ed. Switzerland: Springer; 2016. p. 199-224.
- 33. Wheeler AC, Raspa M, Green A, Bishop E, Bann C, Edwards A, et al. Health and reproductive experiences of women with an FMR1 premutation with and without fragile X premature ovarian insufficiency. Front Genet. 2014 Sep;5:300. DOI 10.3389/fgene.2014.00300.
- 34. Giraldo A, Silva E, Bueno M, Crane C, Pedraza X, Bermúdez A, et al. Retardo mental ligado al sexo. Presencia y ausencia de X frágil. Biomédica. 1985;5(3-4):62-73. DOI 10.7705/biomedica.v5i3-4.1903.
- 35. Payan C, Saldarriaga W, Isaza C, Alzate A. Estudio foco endémico de retardo mental en Ricaurte Valle. Acta Biol Colomb. 2001;6(2):88.
- Saldarriaga W, Tassone F, González-Teshima L, Forero-Forero J, Ayala-Zapata S, Hagerman R. Fragile X Syndrome. Colombia Médica. 2014;45(4):190-8.

